


Abnormal Uterine Bleeding

JANET R. ALBERS, M.D., SHARON K. HULL, M.D., and ROBERT M. WESLEY, M.A.
Southern Illinois University School of Medicine, Springfield, Illinois

Abnormal uterine bleeding is a common presenting symptom in the family practice setting. In women of childbearing age, a methodical history, physical examination, and laboratory evaluation may enable the physician to rule out causes such as pregnancy and pregnancy-related disorders, medications, iatrogenic causes, systemic conditions, and obvious genital tract pathology. Dysfunctional uterine bleeding (anovulatory or ovulatory) is diagnosed by exclusion of these causes. In women of childbearing age who are at high risk for endometrial cancer, the initial evaluation includes endometrial biopsy; saline-infusion sonohysterography or diagnostic hysteroscopy is performed if initial studies are inconclusive or the bleeding continues. Women of childbearing age who are at low risk for endometrial cancer may be assessed initially by transvaginal ultrasonography. Postmenopausal women with abnormal uterine bleeding should be offered dilatation and curettage; if they are poor candidates for general anesthesia or declined dilatation and curettage, they may be offered transvaginal ultrasonography or saline-infusion sonohysterography with directed endometrial biopsy. Medical management of anovulatory dysfunctional uterine bleeding may include oral contraceptive pills or cyclic progestins. Menorrhagia is managed most effectively with nonsteroidal anti-inflammatory drugs or the levonorgestrel intrauterine contraceptive device. Surgical management may include hysterectomy or less invasive, uterus-sparing procedures. (Am Fam Physician 2004;69:1915-26;1931-2. Copyright© 2004 American Academy of Family Physicians.)

 A patient information handout on abnormal uterine bleeding, written by the authors of this article, is provided on page 1931.



Members of various family practice departments develop articles for "Problem-Oriented Diagnosis." This is one in a series from the Department of Family and Community Medicine at Southern Illinois University School of Medicine, Springfield. Guest editor of the series is John G. Bradley, M.D., professor and director of the Decatur Family Practice Residency Program.

See page 1845 for definitions of strength-of-recommendation labels.

Abnormal uterine bleeding is a common but complicated clinical presentation. One national study¹ found that menstrual disorders were the reason for 19.1 percent of 20.1 million visits to physician offices for gynecologic conditions over a two-year period. Furthermore, a reported 25 percent of gynecologic surgeries involve abnormal uterine bleeding.²

Except for self-limited, physiologic withdrawal bleeding that occurs in some newborns, vaginal bleeding before menarche is abnormal.³ In women of childbearing age, abnormal uterine bleeding includes any change in menstrual-period frequency or duration, or amount of flow, as well as bleeding between cycles.⁴ (Amenorrhea, or the cessation of menses for six months or more in nonmenopausal women, is beyond the scope of this article.) In postmenopausal women, abnormal uterine bleeding includes vaginal bleeding 12 months or more after the cessation of menses, or unpredictable bleeding in postmenopausal

women who have been receiving hormone therapy for 12 months or more.⁵

This article presents a practical approach to determining the cause of abnormal uterine bleeding and briefly reviews medical and surgical management.

Etiology and Evaluation of Abnormal Uterine Bleeding

BEFORE MENARCHE

Malignancy, trauma, and sexual abuse or assault are potential causes of abnormal uterine bleeding before menarche. A pelvic examination (possibly under anesthesia) should be performed, because a reported 54 percent of cases involve focal lesions of the genital tract, and 21 percent of these lesions may be malignant.³

CHILDBEARING YEARS

The menstrual cycle has three phases. During the follicular phase, follicle-stimulating hormone levels increase, causing a dominant follicle to mature and produce estrogen in the granulosa cells. With estrogen elevation, menstrual flow ceases,

TABLE 1
Differential Diagnosis of Abnormal Uterine Bleeding

Pregnancy and pregnancy-related conditions	Systemic conditions	Genital tract pathology
Abruptio placentae	Adrenal hyperplasia and Cushing's disease	Infections: cervicitis, endometritis, myometritis, salpingitis
Ectopic pregnancy	Blood dyscrasias, including leukemia and thrombocytopenia	Neoplastic entities
Miscarriage	Coagulopathies	Benign anatomic abnormalities: adenomyosis, leiomyomata, polyps of the cervix or endometrium
Placenta previa	Hepatic disease	Premalignant lesions: cervical dysplasia, endometrial hyperplasia
Trophoblastic disease	Hypothalamic suppression (from stress, weight loss, excessive exercise)	Malignant lesions: cervical squamous cell carcinoma, endometrial adenocarcinoma, estrogen-producing ovarian tumors, testosterone-producing ovarian tumors, leiomyosarcoma
Medications and iatrogenic causes	Pituitary adenoma or hyperprolactinemia	Trauma: foreign body, abrasions, lacerations, sexual abuse or assault
Anticoagulants ⁷	Polycystic ovary syndrome	Dysfunctional uterine bleeding (diagnosis of exclusion)
Antipsychotics ⁷	Renal disease	
Corticosteroids ⁷	Thyroid disease	
Herbal and other supplements: ginseng, ginkgo, soy ⁷		
Hormone replacement		
Intrauterine devices		
Oral contraceptive pills, including progestin-only pills		
Selective serotonin reuptake inhibitors ⁷		
Tamoxifen (Nolvadex) ⁷		
Thyroid hormone replacement		

Information from references 7 and 8.

the endometrium proliferates, and positive feedback is exerted on luteinizing hormone (LH), resulting in the ovulatory phase. During the luteal phase, progesterone elevation halts proliferation of the endometrium and promotes its differentiation; progesterone production by the corpus luteum diminishes, causing endometrial shedding, or menstruation. A menstrual cycle of fewer than 21 days or more than 35 days or a menstrual flow of fewer than two days or more than seven days is considered abnormal.^{6(pp201-38)}

Pregnancy is the first consideration in women of childbearing age who present with abnormal uterine bleeding (*Table 1*).^{7,8} Potential causes of pregnancy-related bleeding include spontaneous pregnancy loss (miscarriage), ectopic pregnancy, placenta previa, abruptio placentae, and trophoblastic disease. Patients should be questioned about cycle patterns, contraception, and sexual

activity. A bimanual pelvic examination (seeking uterine enlargement), a beta-subunit human chorionic gonadotropin test, and pelvic ultrasonography are useful in establishing or ruling out pregnancy and pregnancy-related disorders.

Next, iatrogenic causes of abnormal uterine bleeding should be explored. Bleeding may be induced by medications, including anticoagulants, selective serotonin reuptake inhibitors, antipsychotics, corticosteroids, hormonal medications, and tamoxifen (Nolvadex). Herbal substances, including ginseng, ginkgo, and soy supplements, may cause menstrual irregularities by altering estrogen levels or clotting parameters.⁹

Once pregnancy and iatrogenic causes have been excluded, patients should be evaluated for systemic disorders, particularly thyroid, hematologic, hepatic, adrenal, pituitary, and hypothy-

TABLE 2

Evaluation of Abnormal Uterine Bleeding

<i>Diagnostic step</i>	<i>Pertinent signs, symptoms, and tests</i>	<i>Conditions</i>
History	Pelvic pain	Miscarriage, ectopic pregnancy, PID, trauma, sexual abuse or assault
	Nausea, weight gain, urinary frequency, fatigue	Pregnancy
	Weight gain, cold intolerance, constipation, fatigue	Hypothyroidism
	Weight loss, sweating, palpitations	Hyperthyroidism
	Easy bruising, tendency to bleed	Coagulopathy
	Jaundice, history of hepatitis	Liver disease
	Hirsutism, acne, acanthosis nigricans, obesity	Polycystic ovary syndrome
	Postcoital bleeding	Cervical dysplasia, endocervical polyps
	Galactorrhea, headache, visual-field disturbance	Pituitary adenoma
	Weight loss, excessive exercise, stress	Hypothalamic suppression
Physical examination	Thyromegaly, weight gain, edema	Hypothyroidism
	Thyroid tenderness, tachycardia, weight loss, velvety skin	Hyperthyroidism
	Bruising, jaundice, hepatomegaly	Liver disease
	Enlarged uterus	Pregnancy, leiomyoma, uterine cancer
	Firm, fixed uterus	Uterine cancer
	Adnexal mass	Ovarian tumor, ectopic pregnancy, cyst
Laboratory tests	Uterine tenderness, cervical motion tenderness	PID, endometritis
	Beta-subunit human chorionic gonadotropin	Pregnancy
	Complete blood count with platelet count and coagulation studies	Coagulopathy
	Liver function tests, prothrombin time	Liver disease
	Thyroid-stimulating hormone	Hypothyroidism, hyperthyroidism
	Prolactin	Pituitary adenoma
	Blood glucose	Diabetes mellitus
	DHEA-S, free testosterone, 17 α -hydroxyprogesterone if hyperandrogenic	Ovarian or adrenal tumor
	Papanicolaou smear	Cervical dysplasia
	Cervical testing for infection	Cervicitis, PID
Imaging and tissue sampling	Endometrial biopsy or dilatation and curettage	Hyperplasia, atypia, or adenocarcinoma
	Transvaginal ultrasonography	Pregnancy, ovarian or uterine tumors
	Saline-infusion sonohysterography	Intracavitary lesions, polyps, submucous fibroids
	Hysteroscopy	Intracavitary lesions, polyps, submucous fibroids

PID = pelvic inflammatory disease; DHEA-S = dehydroepiandrosterone sulfate.

lamic conditions (Table 2). Menstrual irregularities are associated with both hypothyroidism (23.4 percent of cases) and hyperthyroidism (21.5 percent of cases).¹⁰ [Strength of recommendation (SOR) B. Consistent cohort studies] Thyroid function tests may help the physician determine the etiology.

Inherited coagulopathy has been shown to be the underlying cause of abnormal uterine bleeding in 18 percent of white women and 7 percent of black women with menorrhagia.¹¹ These patients may present in adolescence with severe menstrual bleeding or frequent bruising. A complete blood count with platelet count should be obtained. If a coagulation defect is

suspected, consultation with a hematologist may be the most cost-effective option in the absence of reasonable screening tests for specific abnormalities.¹¹ Because jaundice and hepatomegaly may suggest underlying acquired coagulopathy, liver function tests should be considered.

Obesity, acne, hirsutism, and acanthosis nigricans may be signs of polycystic ovary syndrome or diabetes mellitus. Polycystic ovary syndrome is associated with unopposed estrogen stimulation, elevated androgen levels, and insulin resistance, and is a common cause of anovulation.^{6(p499),12}

The presence of galactorrhea, as determined by the history or physical examination, may

Dysfunctional uterine bleeding is diagnosed by excluding pregnancy, iatrogenic causes, systemic conditions, and genital tract pathology.

indicate underlying hyperprolactinemia, which can cause oligo-ovulation or eventual amenorrhea. A prolactin level confirms the diagnosis of hyperprolactinemia. Hypothalamic suppression secondary to eating disorders, stress, or excessive exercise may induce anovulation, which sometimes manifests as irregular and heavy menstrual bleeding or amenorrhea.

Genital tract pathology may be associated with intermenstrual, postcoital, and heavy menstrual bleeding.⁴ Any history of abnormal Papanicolaou (Pap) smears, sexually transmitted disease, gynecologic surgery, trauma, or sexual abuse should be elicited. Uterine fibroids, endometrial polyps, adenomyosis, endometrial hyperplasia and atypia, and endometrial cancer should be excluded.¹³

The evaluation of postmenarchal women who present with abnormal uterine bleeding includes a pelvic examination, as well as a Pap smear if appropriate, to look for vulvar or vaginal lesions, signs of trauma, and cervical polyps or dysplasia. Cervical dysplasia seldom causes abnormal uterine bleeding, but it may be associated with postcoital bleeding.¹⁴ Cervical cultures may be indicated if the patient is at risk for infection or if symptoms of infection are present. A bimanual examination in the postmenarchal woman may reveal tenderness associated with infection, an adnexal mass consistent with an ovarian neoplasm or cyst, or uterine enlargement consistent with fibroids, pregnancy, or a tumor.

Because endometrial abnormalities are present in 31 percent of patients with a Pap result of "atypical glandular cells of undetermined significance, favor endometrial origin," endometrial biopsy is indicated.¹⁵ [SORB, observational studies] Transvaginal ultrasonography may be

useful in delineating the underlying cause of abnormal uterine bleeding that is associated with uterine enlargement or an adnexal mass. Even if the pelvic examination is normal, further evaluation of the endometrium may be required to eliminate less obvious abnormalities.

Dysfunctional uterine bleeding, with both anovulatory and, less commonly, ovulatory⁴ causes, occurs during the childbearing years. It is a diagnosis of exclusion and is made only after pregnancy, iatrogenic causes, systemic conditions, and obvious genital tract pathology have been ruled out (*Figure 1*).^{2,16}

Anovulatory dysfunctional uterine bleeding is a disturbance of the hypothalamic-pituitary-ovarian axis that results in irregular, prolonged, and sometimes heavy menstrual bleeding. It may occur immediately after menarche but before maturation of the hypothalamic-pituitary-ovarian axis, or it may occur during perimenopause, when declining estrogen levels fail to regularly stimulate the LH surge and resulting ovulation.

Unopposed estrogen stimulation may lead to endometrial proliferation and hyperplasia. Without sufficient progesterone to stabilize and differentiate the endometrium, this mucous membrane becomes fragile and sloughs irregularly. Estrogen also affects uterine vascular tone, angiogenesis, prostaglandin formation, and endometrial nitric oxide production.⁴

Ovulatory dysfunctional bleeding may include polymenorrhea, oligomenorrhea, midcycle spotting, and menorrhagia (*Table 3*).^{6(pp575-9)} Polymenorrhea, a presumed luteal-phase dysfunction, results in shortened cycles (less than 21 days), whereas oligomenorrhea, a prolonged follicular-phase dysfunction, results in lengthened cycles (more than 35 days). Midcycle spotting occurs before ovulation as the estrogen levels decline.⁶ Menorrhagia is regularly occurring heavy menstrual bleeding (more than 80 mL per cycle) and may result from the loss of local endometrial hemostasis.

Further Evaluation Based on Risk Factors for Endometrial Cancer

Further evaluation of abnormal uterine

Abnormal Uterine Bleeding in Women of Childbearing Age

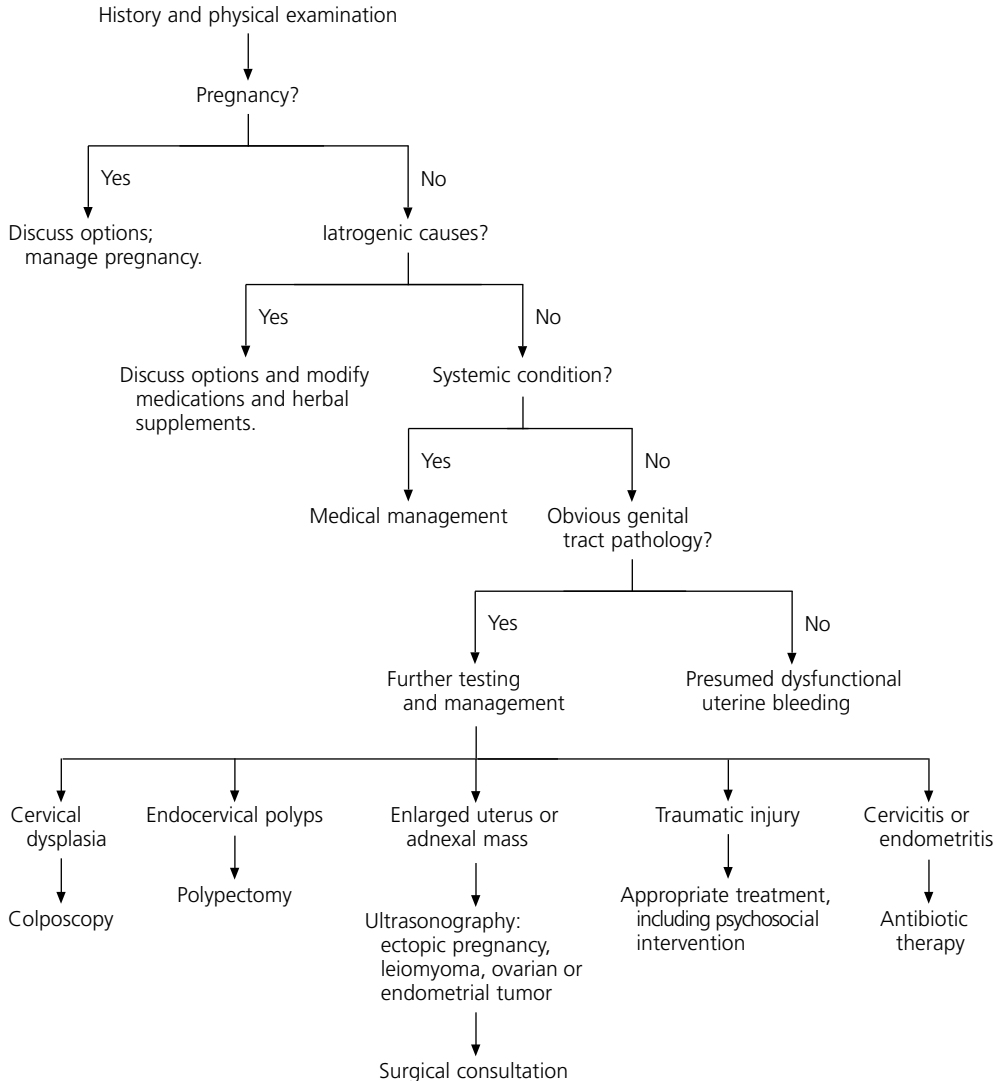

FIGURE 1. Sequential steps through the differential diagnosis of abnormal uterine bleeding in women of childbearing age.

Information from references 2 and 16.

bleeding depends on the patient's age and the presence of risk factors for endometrial cancer, which include anovulatory cycles, obesity, nulliparity, age greater than 35 years, and tamoxifen therapy.^{17,18} Initially, medical management is recommended for premenopausal women at low risk for endometrial carcinoma who are diagnosed with presumed dysfunctional uterine bleeding.

Diabetes is a demonstrated risk factor for endometrial cancer.¹⁷ Women with long or irregular cycles are at risk for developing type 2 diabetes and therefore should undergo diabetes screening.¹⁹

Endometrial cancer is rare in 15- to 18-year-old females.¹⁸ Therefore, most adolescents with dysfunctional uterine bleeding can be treated safely with hormone therapy and observation, without diagnostic testing.²⁰

The risk of developing endometrial cancer increases with age.¹⁸ The overall incidence of this cancer is 10.2 cases per 100,000 in women aged 19 to 39 years. The incidence more than doubles from 2.8 cases per 100,000 in those aged 30 to 34 years to 6.1 cases per 100,000 in those aged 35 to 39 years. In women aged 40 to 49 years, the incidence of endometrial

TABLE 3
Terms Used to Describe Abnormal Uterine Bleeding

<i>Term</i>	<i>Abnormal uterine bleeding pattern</i>
Oligomenorrhea	Bleeding occurs at intervals of > 35 days and usually is caused by a prolonged follicular phase.
Polymenorrhea	Bleeding occurs at intervals of < 21 days and may be caused by a luteal-phase defect.
Menorrhagia	Bleeding occurs at normal intervals (21 to 35 days) but with heavy flow (≥ 80 mL) or duration (≥ 7 days).
Menometrorrhagia	Bleeding occurs at irregular, noncyclic intervals and with heavy flow (≥ 80 mL) or duration (≥ 7 days).
Amenorrhea	Bleeding is absent for 6 months or more in a nonmenopausal woman.
Metrorrhagia or bleeding intermenstrual	Irregular bleeding occurs between ovulatory cycles; causes to consider include cervical disease, intrauterine device, endometritis, polyps, submucous myomas, endometrial hyperplasia, and cancer.
Midcycle spotting	Spotting occurs just before ovulation, usually because of a decline in the estrogen level.
Postmenopausal bleeding	Bleeding recurs in a menopausal woman at least 1 year after cessation of cycles.
Acute emergent abnormal uterine bleeding	Bleeding is characterized by significant blood loss that results in hypovolemia (hypotension or tachycardia) or shock.
Dysfunctional uterine bleeding	This ovulatory or anovulatory bleeding is diagnosed after the exclusion of pregnancy or pregnancy-related disorders, medications, iatrogenic causes, obvious genital tract pathology, and systemic conditions.

Information from reference 6.

The Authors

JANET R. ALBERS, M.D., is associate professor and associate chair in the Department of Family and Community Medicine at Southern Illinois University (SIU) School of Medicine, Springfield, where she is also director of the family practice residency program. Dr. Albers received her medical degree from SIU School of Medicine and completed a family practice residency at Mayo Graduate School of Medicine, Rochester, Minn.

SHARON K. HULL, M.D., currently is on professional development leave from SIU School of Medicine, where she is assistant professor in the Department of Family and Community Medicine and clinical assistant professor in the Department of Medical Education. Dr. Hull earned her medical degree at SIU School of Medicine and completed a family practice residency at Union Hospital Family Practice Center, Terre Haute, Ind.

ROBERT M. WESLEY, M.A., is director of research and program development in the Department of Family and Community Medicine at SIU School of Medicine. He received a master's degree in sociology/anthropology from Sangamon State University, Springfield, Ill.

Address correspondence to Janet R. Albers, M.D., Southern Illinois University School of Medicine, Springfield Family Practice Residency Program, 520 N. 4th St., Springfield, IL 62702 (e-mail: jalbers@siumed.edu). Reprints are not available from the authors.

carcinoma is 36.5 cases per 100,000. Thus, the American College of Obstetricians and Gynecologists recommends endometrial evaluation in women aged 35 years and older who have abnormal uterine bleeding.²¹ [SORC, consensus guideline]

Endometrial evaluation (including imaging and tissue sampling) for subtle genital tract pathology is recommended in patients who are at high risk for endometrial cancer and in patients at low risk who continue bleeding abnormally despite medical management.²¹

Imaging and Tissue Sampling

The sensitivity of endometrial biopsy for the detection of endometrial abnormalities has been reported to be as high as 96 percent.²² How-

ever, this office-based procedure may miss up to 18 percent of focal lesions,²³ including polyps and fibroids, because only a small part of the endometrium may be sampled at any one time. Although endometrial biopsy has high sensitivity for endometrial carcinoma,^{24,25} its sensitivity for detecting atypical endometrial hyperplasia may be as low as 81 percent.²⁵ [Reference 25: SOR B, meta-analysis of lower quality/inconsistent studies]

Transvaginal ultrasonography may reveal leiomyoma, endometrial thickening, or focal masses. Although this imaging modality may miss endometrial polyps and submucous fibroids, it is highly sensitive for the detection of endometrial cancer (96 percent) and endometrial abnormality (92 percent).²⁶ [SORA, meta-analysis of consistent, good-quality studies] Compared with dilatation and curettage, endometrial evaluation with transvaginal ultrasonography misses 4 percent more cancers,^{26,27} but it may be the most cost-effective initial test in women at low risk for endometrial cancer who have abnormal uterine bleeding that does not respond to medical management.²⁸

Saline-infusion sonohysterography bolsters the diagnostic power of transvaginal ultrasonography. This technique entails ultrasound visualization after 5 to 10 mL of sterile saline has been instilled in the endometrial cavity. Its sensitivity and specificity for endometrial cancer are comparable with the high sensitivity and specificity of diagnostic hysteroscopy.²⁹ [SOR B, meta-analysis with significant heterogeneity] Saline-infusion sonohysterography is more accurate than transvaginal ultrasonography in diagnosing intracavitary lesions^{30,31} and is more accurate than hysteroscopy in diagnosing endometrial hyperplasia.³² The combination of directed endometrial biopsy and saline-infusion sonohysterography results in a sensitivity of 95 to 97 percent and a specificity of 70 to 98 percent for the identification of endometrial abnormality.^{33,34} [References 33 and 34: SOR B, diagnostic cohort studies]

Although dilatation and curettage has been the gold standard for diagnosing endometrial

cancer,³⁵ it no longer is considered to be therapeutic for abnormal uterine bleeding; furthermore, it is limited in its ability to access the tubal cornua of the uterus.³⁶ Hysteroscopy with biopsy provides more information than dilatation and curettage alone³⁷ and rivals the combination of saline-infusion sonohysterography and endometrial biopsy in its ability to diagnose polyps, submucous fibroids, and other sources of abnormal uterine bleeding.³¹

Postmenopausal women with abnormal uterine bleeding, including those who have been receiving hormone therapy for more than 12 months, should be offered dilatation and curettage for evaluation of the endometrium (96 percent sensitivity for the detection of cancer, with a 2 to 6 percent false-negative rate).²⁶ Postmenopausal women who are poor candidates for general anesthesia and those who decline dilatation and curettage may be offered transvaginal ultrasonography or saline-infusion sonohysterography with endometrial biopsy.

Further research is necessary to determine the best method for evaluating the endometrium in patients with abnormal uterine bleeding. However, based on current evidence, saline-infusion sonohysterography with endometrial biopsy appears to provide the most complete evaluation with the least risk^{33,34} (Figures 2^{23,26,38} and 3).

Medical Management

ANOVLATORY DYSFUNCTIONAL UTERINE BLEEDING

Oral contraceptive pills (OCPs) are used for cycle regulation and contraception. In patients with irregular cycles secondary to chronic anovulation or oligo-ovulation, OCPs help to prevent the risks associated with prolonged unopposed estrogen stimulation of the endometrium. OCPs effectively manage anovulatory bleeding in premenopausal and perimenopausal women. Treatment with cyclic progestins for five to 12 days per month is preferred when OCP use is contraindicated, such as in smokers over age 35 and women at risk for thromboembolism²¹ (Table 4).^{16,39,40}

**Presumed Dysfunctional Uterine Bleeding in Women of Childbearing Age:
Evaluation Based on Risk Factors for Endometrial Cancer**



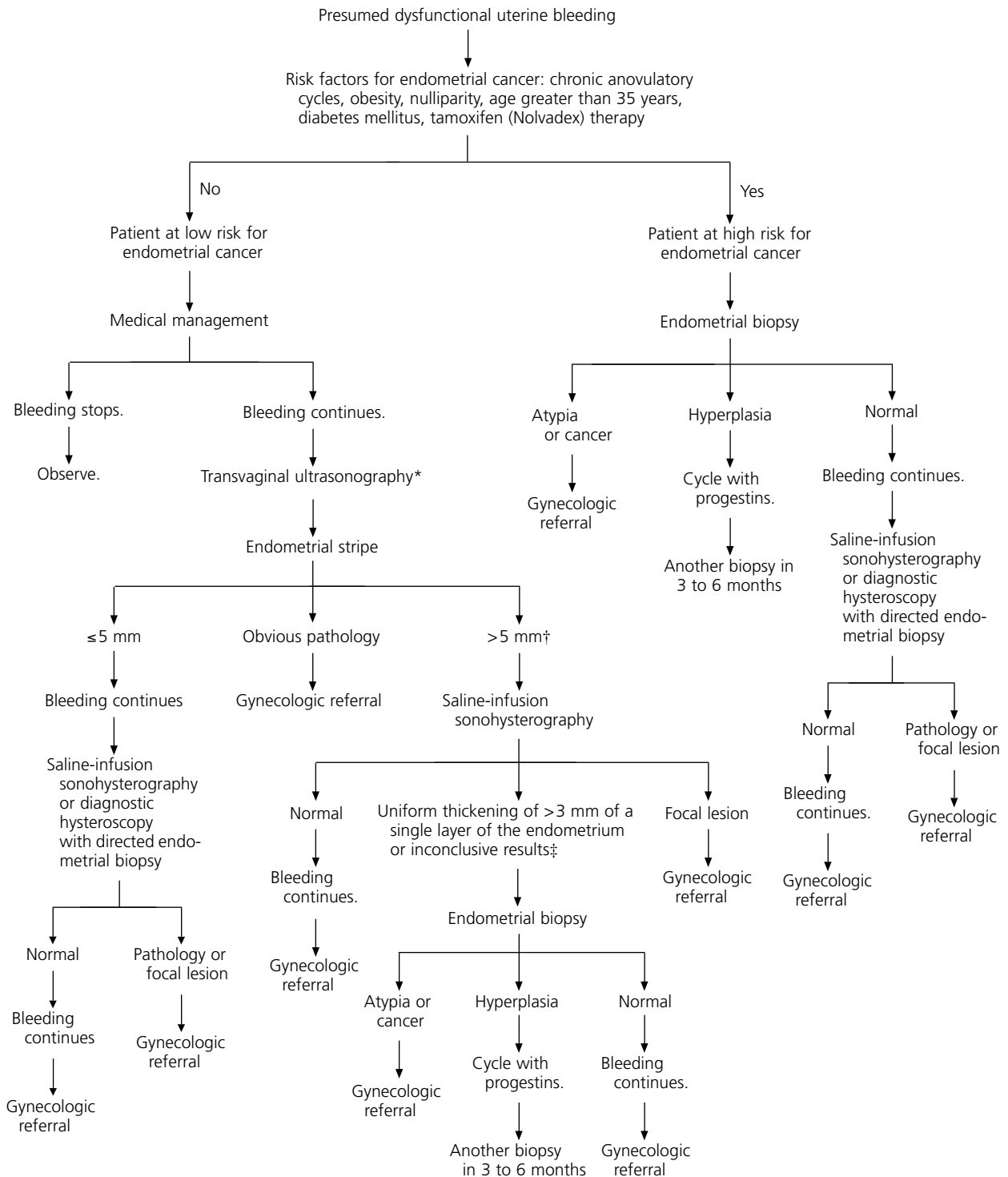

*—Transvaginal ultrasonography ideally is performed during the late proliferative phase.

†—Some investigators^{26,38} consider an endometrial stripe of 7 to 8 mm or larger to be abnormal in premenopausal or perimenopausal women.

‡—These determinants are based on information from reference 23.

FIGURE 2. Evaluation of women of childbearing age with presumed dysfunctional uterine bleeding, based on risk for endometrial cancer.

Abnormal Uterine Bleeding in Postmenopausal Women



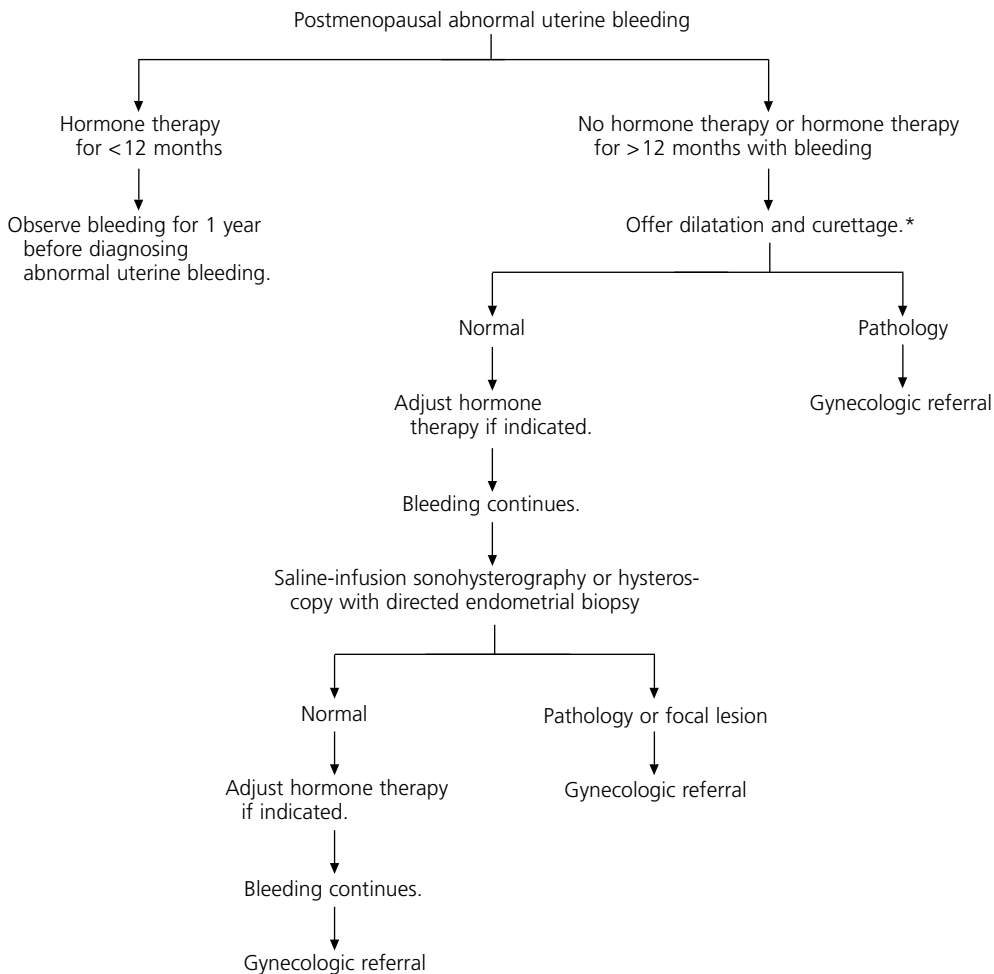

*—Postmenopausal women who are poor candidates for general anesthesia or who decline dilatation and curettage may be offered transvaginal ultrasonography or saline-infusion sonohysterography with endometrial biopsy.

FIGURE 3. Evaluation of abnormal uterine bleeding in postmenopausal women.

OVULATORY DYSFUNCTIONAL UTERINE BLEEDING

Medical therapy for menorrhagia primarily includes nonsteroidal anti-inflammatory drugs (NSAIDs) and the levonorgestrel-releasing intrauterine system (Mirena). The U.S. Food and Drug Administration has approved the use of

mefenamic acid (Ponstel), an NSAID, for the treatment for menorrhagia; this agent is well tolerated.⁴¹ [SOR A, meta-analysis] The levonorgestrel contraceptive device has been shown to decrease menstrual blood loss significantly and to be superior to cyclic progestins for this purpose.⁴² [SOR A, meta-analysis]

TABLE 4
Medical Management of Anovulatory Dysfunctional Uterine Bleeding

<i>Agent</i>	<i>Dosage</i>	<i>Purpose of treatment</i>
Combination OCP*	20 to 35 mcg of ethinyl estradiol plus a progestin; monophasic or triphasic pill taken daily; transdermal forms also are available.	Cycle regulation Contraception Prevention of endometrial hyperplasia
	35-mcg pill from twice daily to every six hours for five to seven days until menses is stopped, followed by taper to one pill daily for completion of 28-day pack; then one OCP packet per month for three to six months	Management of nonemergency heavy bleeding
Conjugated estrogens, IV (Premarin)	25 mg IV every 4 to 6 hours until bleeding ceases, or for 24 hours; then OCP as above	Management of acute emergency bleeding
Progestins		
Medroxyprogesterone acetate (Provera)	5 or 10 mg per day for 5 to 10 days per month	Cycle regulation
Norethindrone acetate (Aygestin)	2.5 to 10 mg per day for 5 to 10 days per month	Prevention of endometrial hyperplasia
Micronized progesterone (Prometrium)	200 mg per day for 12 days per month	

OCP = oral contraceptive pill; IV = intravenous.

*—OCPs should not be used in smokers 35 years and older, or in women at risk for thromboembolism.

Adapted with permission from Apgar BS, Greenberg G. Using progestins in clinical practice. *Am Fam Physician* 2000;62:1839-46, 1849-50, with additional information from references 16 and 40.

TABLE 5
Surgical Management of Abnormal Uterine Bleeding

<i>Surgical procedure</i>	<i>Reason for surgery</i>
Operative hysteroscopy	Intracavitary structural abnormalities
Myomectomy (abdominal, laparoscopic, hysteroscopic)	Leiomyoma
Transcervical endometrial resection	Treatment-resistant menorrhagia or menometrorrhagia
Endometrial ablation (using various energy systems, principally thermal balloon or rollerball)	Treatment-resistant menorrhagia or menometrorrhagia; secondarily for management of treatment-resistant acute uterine hemorrhage
Uterine artery embolization	Leiomyoma
Hysterectomy	Atypical hyperplasia, endometrial cancer, or bleeding that does not respond to less invasive uterus-sparing surgeries

Although the effect of OCPs on menorrhagia has not been well studied, one small randomized trial comparing OCPs, mefenamic acid, naproxen, and danazol showed no significant difference in their effectiveness in treating menorrhagia.⁴³ [SOR B, single randomized controlled trial] Side effects and cost limit the use of androgens such as danazol and gonadotropin-releasing hormone agonists in the treatment of menorrhagia, but these agents may be used for short-term endometrial thinning before ablation is performed.⁴⁴ [SOR A, meta-analysis]

Antifibrinolytics significantly reduce heavy menstrual bleeding. However, these agents are used infrequently because of concerns about safety (i.e., potential for thromboembolism).⁴⁵

Intravenous administration of conjugated estrogens (Premarin) may be required in women

with acute uterine hemorrhage.⁴⁰ [SORB, single randomized controlled study]

Surgical Management

When medical therapy fails or is contraindicated, surgical intervention may be required. Hysterectomy is the treatment of choice when adenocarcinoma is diagnosed, and this procedure also should be considered when biopsy specimens contain atypia.¹³ Hysterectomy and various uterus-sparing surgical procedures for the treatment of abnormal uterine bleeding are beyond the scope of this article but are listed in *Table 5*.

The authors indicate that they do not have any conflicts of interest. Sources of funding: none reported.

REFERENCES

- Nicholson WK, Ellison SA, Grason H, Powe NR. Patterns of ambulatory care use for gynecologic conditions: a national study. *Am J Obstet Gynecol* 2001;184:523-30.
- Goodman A. Abnormal genital tract bleeding. *Clin Cornerstone* 2000;3:25-35.
- Hill NC, Oppenheimer LW, Morton KE. The aetiology of vaginal bleeding in children. A 20-year review. *Br J Obstet Gynaecol* 1989;96:467-70.
- Livingstone M, Fraser IS. Mechanisms of abnormal uterine bleeding. *Hum Reprod Update* 2002;8:60-7.
- Lethaby A, Farquhar C, Sarkis A, Roberts H, Jepson R, Barlow D. Hormone replacement therapy in postmenopausal women: endometrial hyperplasia and irregular bleeding. *Cochrane Database Syst Rev* 2003;(4):CD000402.
- Speroff L, Glass RH, Kase NG. *Clinical gynecologic endocrinology and infertility*. 6th ed. Baltimore: Lippincott Williams & Wilkins, 1999:201-38,499,575-9.
- Shwayder JM. Pathophysiology of abnormal uterine bleeding. *Obstet Gynecol Clin North Am* 2000;27:219-34.
- Oriel KA, Schrager S. Abnormal uterine bleeding. *Am Fam Physician* 1999;60:1371-80.
- ACOG practice bulletin. Clinical management guidelines for obstetrician-gynecologists. Use of botanicals for management of menopausal symptoms. *Obstet Gynecol* 2001;96(6 suppl):1-11.
- Krassas GE. Thyroid disease and female reproduction. *Fertil Steril* 2000;74:1063-70.
- Dilley A, Drews C, Miller C, Lally C, Austin H, Ramaswamy D, et al. Von Willebrand disease and other inherited bleeding disorders in women with diagnosed menorrhagia. *Obstet Gynecol* 2001;97:630-6.
- Franks S. Polycystic ovary syndrome [published correction appears in *N Engl J Med* 1995;333:1435]. *N Engl J Med* 1995;333:853-61.
- Ferenczy A, Gelfand MM. Hyperplasia versus neoplasia: two tracks for the endometrium. *Contemp OB/GYN* 1986;28:79-96.
- Rosenthal AN, Panoskaltis T, Smith T, Soutter WP. The frequency of significant pathology in women attending a general gynaecological service for post-coital bleeding. *BJOG* 2001;108:103-6.
- Chhieng DC, Elgert P, Cohen JM, Cangiarella JF. Clinical implications of atypical glandular cells of undetermined significance, favor endometrial origin. *Cancer* 2001;93:351-6.
- Appar BS. Dysmenorrhea and dysfunctional uterine bleeding. *Prim Care* 1997;24:161-78.
- Brinton LA, Berman ML, Mortel R, Twiggs LB, Barrett RJ, Wilbanks GD, et al. Reproductive, menstrual, and medical risk factors for endometrial cancer: results from a case-control study. *Am J Obstet Gynecol* 1992;167:1317-25.
- Ries LA, Eisner MP, Kosary CL, Hankey BF, Miller BA, Clegg L, et al., eds. *SEER cancer statistics review, 1975-2000*. Bethesda, Md.: National Cancer Institute, 2003. Accessed March 23, 2004, at http://seer.cancer.gov/csr/1975_2000.
- Solomon CG, Hu FB, Dunaif A, Rich-Edwards J, Willett WC, Hunter DJ, et al. Long or highly irregular menstrual cycles as a marker for risk of type 2 diabetes mellitus. *JAMA* 2001;286:2421-6.
- Elford KJ, Spence JE. The forgotten female: pediatric and adolescent gynecological concerns and their reproductive consequences. *J Pediatr Adolesc Gynecol* 2002;15:65-77.
- ACOG practice bulletin. Management of anovulatory bleeding. *Int J Gynaecol Obstet* 2001;73:263-71.
- Stovall TG, Ling FW, Morgan PL. A prospective, randomized comparison of the Pipelle endometrial sampling device with the Novak curette. *Am J Obstet Gynecol* 1991;165(5 pt 1):1287-90.
- Goldstein SR, Zeltser I, Horan CK, Snyder JR, Schwartz LB. Ultrasonography-based triage for perimenopausal patients with abnormal uterine bleeding. *Am J Obstet Gynecol* 1997;177:102-8.
- Clark TJ, Mann CH, Shah N, Khan KS, Song F, Gupta JK. Accuracy of outpatient endometrial biopsy in the diagnosis of endometrial cancer: a systematic quantitative review. *BJOG* 2002;109:313-21.
- Dijkhuizen FP, Mol BW, Brolmann HA, Heintz AP. The accuracy of endometrial sampling in the diagnosis of patients with endometrial carcinoma and hyperplasia: a meta-analysis. *Cancer* 2000;8:1765-72.
- Tabor A, Watt HC, Wald NJ. Endometrial thickness as a test for endometrial cancer in women with postmenopausal vaginal bleeding. *Obstet Gynecol* 2002;99:663-70.
- Smith-Bindman R, Kerlikowske K, Feldstein VA, Subak L, Scheidler J, Segal M, et al. Endovaginal ultrasound to exclude endometrial cancer and other endometrial abnormalities. *JAMA* 1998;280:1510-7.
- Medverd JR, Dubinsky TJ. Cost analysis model: US versus endometrial biopsy in evaluation of peri- and postmenopausal abnormal vaginal bleeding. *Radi-*

Abnormal Uterine Bleeding

- ology 2002;222:619-27.
29. Clark TJ, Voit D, Gupta JK, Hyde C, Song F, Khan KS. Accuracy of hysteroscopy in the diagnosis of endometrial cancer and hyperplasia: a systematic quantitative review. *JAMA* 2002;288:1610-21.
 30. De Vries LD, Dijkhuizen FP, Mol BW, Brolmann HA, Moret E, Heintz AP. Comparison of transvaginal sonography, saline infusion sonography, and hysteroscopy in premenopausal women with abnormal uterine bleeding. *J Clin Ultrasound* 2000;28:217-23.
 31. Krampl E, Bourne T, Hurlen-Solbakken H, Istre O. Transvaginal ultrasonography, sonohysterography and operative hysteroscopy for the evaluation of abnormal uterine bleeding. *Acta Obstet Gynecol Scand* 2001;80:616-22.
 32. Widrich T, Bradley LD, Mitchinson AR, Collins RL. Comparison of saline infusion sonography with office hysteroscopy for the evaluation of the endometrium. *Am J Obstet Gynecol* 1996;174:1327-34.
 33. O'Connell LP, Fries MH, Zeringue E, Brehm W. Triage of abnormal postmenopausal bleeding: a comparison of endometrial biopsy and transvaginal sonohysterography versus fractional curettage with hysteroscopy. *Am J Obstet Gynecol* 1998;178:956-61.
 34. Mihm LM, Quick VA, Brumfield JA, Connors AF Jr, Finnerty JJ. The accuracy of endometrial biopsy and saline sonohysterography in the determination of the cause of abnormal uterine bleeding. *Am J Obstet Gynecol* 2002;186:858-60.
 35. Ben-Yehuda OM, Kim YB, Leuchter RS. Does hysteroscopy improve upon the sensitivity of dilatation and curettage in the diagnosis of endometrial hyperplasia or carcinoma? *Gynecol Oncol* 1998; 68:4-7.
 36. Bettocchi S, Ceci O, Vicino M, Marelllo F, Impedovo L, Selvaggi L. Diagnostic inadequacy of dilatation and curettage. *Fertil Steril* 2001;75:803-5.
 37. Gimpelson RJ. Panoramic hysteroscopy with directed biopsies vs. dilatation and curettage for accurate diagnosis. *J Reprod Med* 1984;29:575-8.
 38. Fleischer AC, Wheeler LE, Lindsay I, Hendrix SL, Grabbill S, Kravitz B, et al. An assessment of the value of ultrasonographic screening for endometrial disease in postmenopausal women without symptoms. *Am J Obstet Gynecol* 2001;184:70-5.
 39. Appgar BS, Greenberg G. Using progestins in clinical practice. *Am Fam Physician* 2000;62:1839-46, 1849-50.
 40. DeVore GR, Owens O, Kase N. Use of intravenous Premarin in the treatment of dysfunctional uterine bleeding—a double-blind randomized control study. *Obstet Gynecol* 1982;59:285-91.
 41. Lethaby A, Augood C, Duckitt K. Nonsteroidal anti-inflammatory drugs for heavy menstrual bleeding. *Cochrane Database Syst Rev* 2003;(4):CD000400.
 42. Lethaby AE, Cooke I, Rees M. Progesterone/ progestogen releasing intrauterine systems versus either placebo or any other medication for heavy menstrual bleeding. *Cochrane Database Syst Rev* 2003;(4):CD002126.
 43. Fraser IS, McCarron G. Randomized trial of 2 hormonal and 2 prostaglandin-inhibiting agents in women with a complaint of menorrhagia. *Aust N Z J Obstet Gynaecol* 1991;31:66-70.
 44. Sowter MC, Lethaby A, Singla AA. Pre-operative endometrial thinning agents before endometrial destruction for heavy menstrual bleeding. *Cochrane Database Syst Rev* 2003;(4):CD001124.
 45. Lethaby A, Farquhar C, Cooke I. Antifibrinolytics for heavy menstrual bleeding. *Cochrane Database Syst Rev* 2003;(4):CD000249.