

18207A Flower Hill Way  
Gaithersburg, MD 20879  
P(301) 926 4707  
F(301) 926 4708



Carla B. MacLeod, M.D.  
Surgical Pathology  
FNA / Cytopathology

**PATHOLOGY REPORT / SURGICAL BIOPSY**

**PATIENT:** Doe, Jane

**DOB:** 00/00/0000

**Collected:** 01/27/2002

**Ordering M.D.:** Dr. Smith

**Case #:** S02-0000

**Date Added:** 01/28/2002

**Clinical Dx:** Hemorrhoids

**Record #:** 0000

**Completed:** 01/28/2002

**BIOPSY SITE:** Rectal polyp.

**CLINICAL DATA:** Heme + stools. Hemorrhoids. Rectal polyp.

**DIAGNOSIS:** Tubular adenoma.



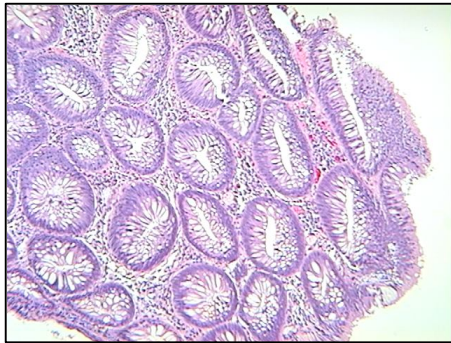

**MICROSCOPIC DESCRIPTION:** Microscopic examination shows tubular adenomatous glands lined by mildly dysplastic tall columnar cells extending to the surface. There is no evidence of high-grade dysplasia/carcinoma.

**GROSS DESCRIPTION:** Received in formalin is a single fragment of tan soft tissue measuring 0.3 cm in diameter. Entirely submitted in one cassette.

**PREVIOUS CASES:** No previous biopsy available.

**Pathologist:** Carla B. MacLeod, M.D.

Notification: Report faxed to Dr. Smith and to the Endoscopy Center on 1/29/02.